

FIG 1

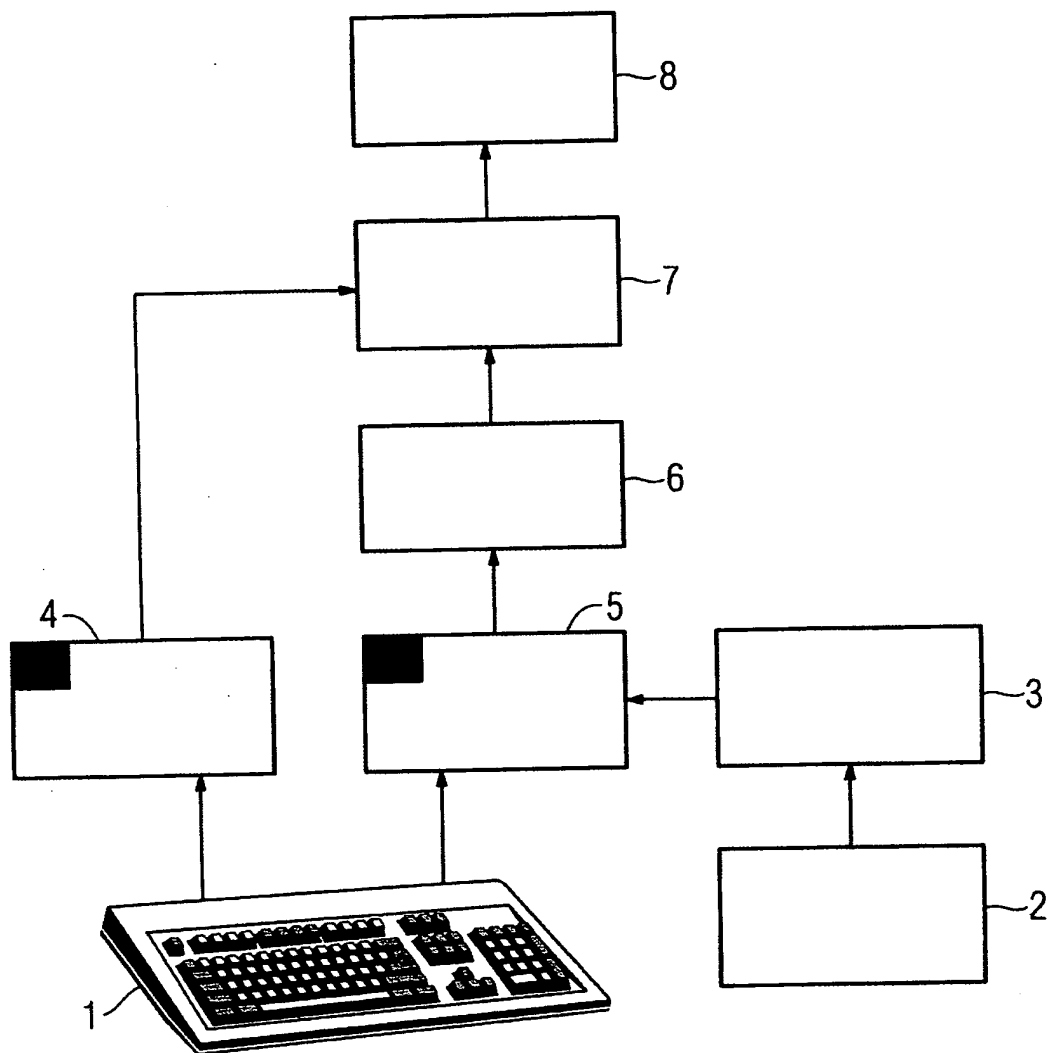

FIG 2

Indication: Diaphoresis. Rule out abnormalities of regional wall movements. Check hypertonic cardiomyopathy. Rule out myocardial infarction. Assess the left of the sputum component from the left ventricle. Rule out an aneurysm of the left ventricle. History: other relevant histories include: further cocaine abuse. Previous CV procedures: Studyinfo. The study was carried out under general anesthesia.



9



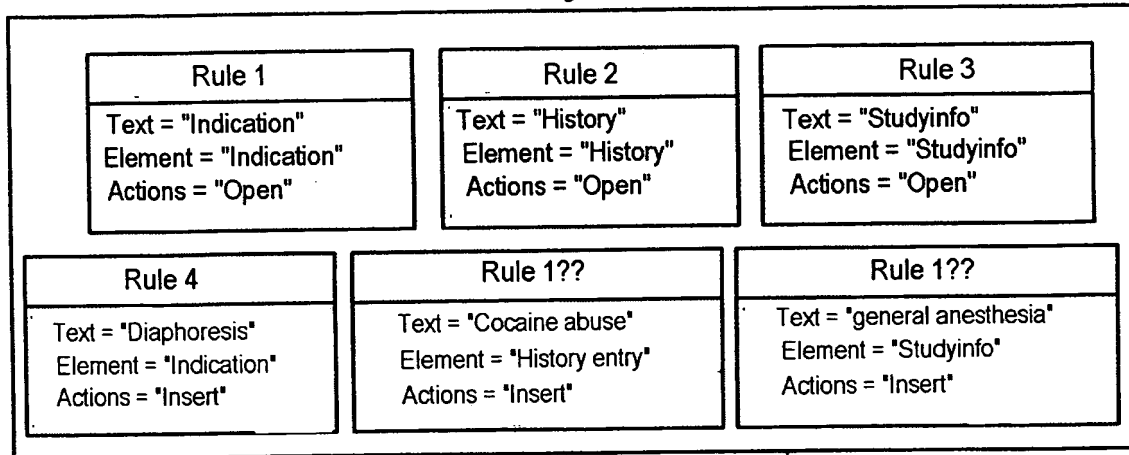

10

11

```

<Report>
<Indications>
<Indication> Diaphoresis</ Indication >. Rule out abnormalities of regional wall movements.
Check hypertonic cardiomyopathy. Rule out myocardial infarction. Assess the left of the
sputum component from the left ventricle. Rule out an aneurysm of the left ventricle.
</Indications>
<History>
Other relevant histories include: further <History entry> Cocaine abuse <History entry>.
Previous CV procedure(s):
</History>
< Studyinfo >
The study was carried out under <Studyinfo> general anesthesia <Studyinfo>.
</Studyinfo>
</Report>

```